

A Splenic Surprise: Navigating Littoral Cell Angioma in an Elderly Patient

Introduction

Littoral Cell Angioma (LCA) is a rare primary vascular tumor of the spleen. Typically, LCAs are incidentally found as a single or multiple benign tumor(s) appearing among the littoral cells which line the venous sinuses of splenic red pulp. While less common, there are also reported cases of malignant subtypes of LCAs. We present a case who was admitted out of concern for intra-abdominal hemorrhage, later finding multiple LCAs identified following splenectomy.

Case Presentation

A 72-year-old female with a past medical history of hypertension and iron deficiency anemia who presented to the Emergency Department following a near-syncopal episode. Before the near fall, she developed abdominal pain, diffuse weakness, and vomiting. The patient's pertinent vitals were a blood pressure of 88/58 mmHg and a heart rate of 106 beats per minute. On physical exam, ecchymosis over the thoracoabdominal area was appreciated. Laboratory studies were concerning for a hemoglobin of 6.8, and platelets 67,000 prompting multiple transfusions of red blood cells and cryoprecipitate. CT abdomen was obtained and revealed hepatosplenomegaly, perihepatic fluid, peri-splenic fluid, and a splenic hematoma. An active Grade 3 splenic rupture prompted splenectomy and a partial liver lobectomy. Subsequent CT imaging was concerning for portal vein thrombosis and two noncommunicating fluid collections in the left upper quadrant and subscapular hepatic region. Pathology from the spleen was significant for multiple hemorrhagic nodules with closely placed sinusoids and cuboidal endothelial cells, compatible with littoral cell angioma. Congo red staining was also concerning for amyloidosis. Patient was treated by oncology with aggressive chemotherapy, but unfortunately had passed away 3 months after admission.

Ryan Kreider, Asad Mussarat, MD, Nikki Arceneaux, MD, Kirandeep Chahal, MD Department of Internal Medicine, LSU Health Science Center New Orleans

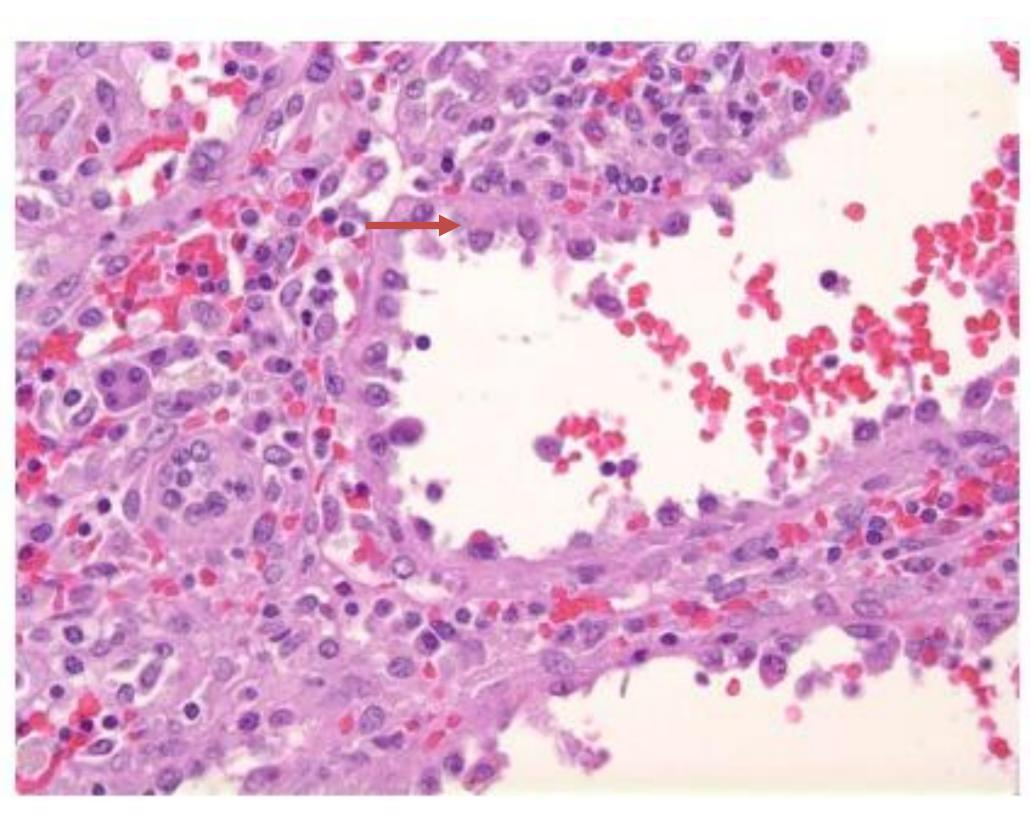

Figure 1: High power view an LCA demonstrates tall columnar endothelial cells that line cyst-like spaces.¹

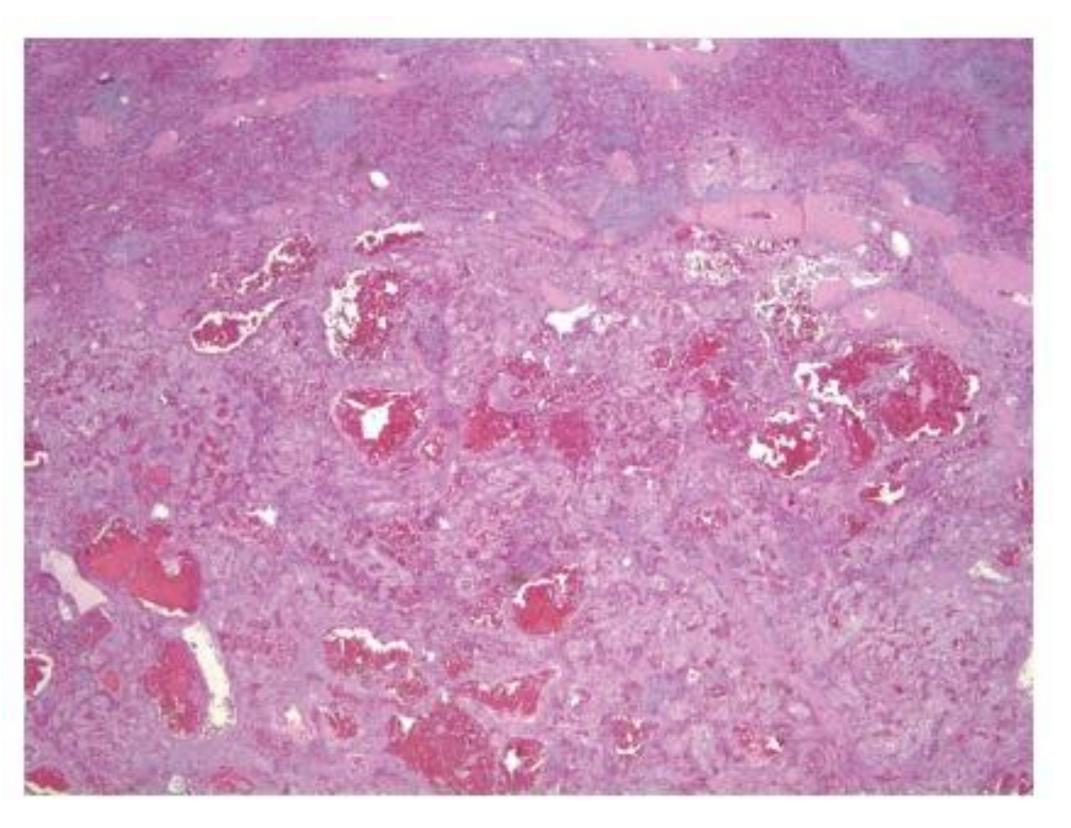

Figure 2: Low power view of an LCA with uninvolved spleen. The tumor has anastomosing vascular channels and cyst-like hemorrhagic spaces.¹

Discussion

Littoral cell angiomas are typically an incidental finding on abdominal imaging, although there have been rare cases of splenic rupture, as seen in this patient. Diagnosis of an LCA involves identifying characteristic morphology (tall columnar endothelial cells lining cyst-like spaces) and utilizing immunohistochemical studies. LCAs are comprised of cells that express histiocytic markers, such as CD68 and lysozyme, and endothelial markers, like CD31 and factor VIII. This contrasts with the surrounding splenic cells, which only have endothelial markers. The current recommended treatment for LCAs is splenectomy with follow-up, given their risk of malignant transformation. In the present case, the patient required a splenectomy secondary to spontaneous splenic rupture, likely due to LCA burden, a rare outcome for this condition. Although LCA has been associated with many inflammatory disorders and malignancies, there has been no documented case associated with amyloidosis.

Conclusion

This case emphasizes the intricate interplay of complex splenic pathologies in elderly patients with multiple comorbidities, underscoring the significance of early recognition and the implementation of comprehensive management strategies to enhance outcomes in these challenging scenarios.

References

¹Bailey A, Vos J, Cardinal J. Littoral cell angioma: A case report. World J Clin Cases. 2015;3(10):894-899. doi:10.12998/wjcc.v3.i10.894

²Falk S, Stutte HJ, Frizzera G. Littoral cell angioma: a novel splenic vascular lesion demonstrating histiocytic differentiation. Am J Surg *Pathol* 1991; 15:1023-1033

³Rai M, Gupta N. Littoral Cell Splenic Angioma. [Updated 2023 Jun] 12]. In: StatPearls [Internet]. Treasure Island (FL): StatPearls Publishing; 2024 Jan-.

L5U Health School of Medicine